

Radiomics in Cancer Radiotherapy: A Review

Jiwoong Jeong¹, Arif Ali¹, Tian Liu¹, Hui Mao², Walter J. Curran¹, Xiaofeng Yang^{1*}

¹*Department of Radiation Oncology and Winship Cancer Institute, Emory University, Atlanta, GA 30322*

²*Department of Radiology and Imaging Sciences and Winship Cancer Institute, Emory University, Atlanta, GA 30322*

*Corresponding to: xiaofeng.yang@emory.edu

Abstract

Radiomics is a nascent field in quantitative imaging that uses advanced algorithms and considerable computing power to describe tumor phenotypes, monitor treatment response, and assess normal tissue toxicity quantifiably. Remarkable interest has been drawn to the field due to its noninvasive nature and potential for diagnosing and predicting patient prognosis. This review will attempt to comprehensively and critically discuss the various aspects of radiomics including its workflow, applications to different modalities, potential applications in cancer radiotherapy, and limitations.

Keywords: Radiomics, review, machine learning, data mining, and multi-modality

1. Introduction

Cancer can be diagnosed and monitored through many different measures such as lab tests, biopsies, and imaging procedures. Minimally invasive lab tests specifically tailored for each cancer can monitor cancer biomarkers such as prostate-specific antigens (PSAs) (1), alpha-fetoprotein (AFP), or carcinoembryonic antigen (CEA) in the blood that might signify cancer progression or treatment response. The dilemma of observing biomarker levels only through laboratory testing is that it is just one measure of specific cancer cells that should be supplemented by other sources of information such as biopsies and medical images.

The standard method to identify and characterize tumors based on genetic and pathologic factors is through tissue biopsies. Biopsies and associated genetic and histopathologic analyses are able to diagnose and provide more information about the cancer but also have limitations. Most tumors are spatially and temporally heterogeneous due to irregularities in metabolism, vasculature, oxygenation, and gene expression. Such heterogeneities can require multiple biopsies to acquire a complete assessment of the tumor, which increases the risk of complications for the patient. However, the use of advanced medical imaging to supplement traditional diagnostic methods has the potential to better assess spatial and temporal tumor dynamics.

Medical imaging including computed tomography (CT), magnetic resonance imaging (MRI), positron emission tomography (PET), and ultrasound (US) can sample the entire tumor non-invasively multiple times while retaining the cellular and genetic information derived from phenotypic patterns. Although medical imaging is an ever advancing and powerful tool, many visible features derived from images are still being assessed qualitatively by humans. These assessments are often quite variable and subjective (2, 3). However, that is not to say that quantitative imaging (QI) methods such as dynamic susceptibility contrast enhanced (DSC) MRI (4) and MRI spectroscopy (5), that quantifies the amount of contrast or biochemical properties within the field of view (FOV) to evaluate blood perfusion and

metabolism are not available. QI methods have the potential to provide a greater insight in the underlying tumor biology and could directly facilitate personalized treatments but are in the process of being integrated into clinical radiation oncology practice and will not be the focus of this review (6). Advancements in medical imaging is currently challenged by the limits of human observation and may be improved with the introduction of more objective and robust methods of extracting features from medical images.

Radiomics involves the high-throughput extraction of advanced quantitative features invisible to the naked eye to objectively and quantitatively describe tumor phenotypes in medical imaging. These radiomics features are 'mined' from medical images using advanced algorithms that examine multiple dimensions of the image such as physical (shape and size), textural (the spatial arrangement of voxels) features, histogram-based, and filtered-based. The papers included in this review were derived from an initial search of the key word "radiomics" in PubMed in the last ten years. Once a considerable amount of papers were gathered, the relevant sources from these papers were also added to a manual review for a more complete view of the field of radiomics. Since other reviews of radiomics have shown the detailed workflow and much greater data extraction from medical images paving way for more personalized cancer therapy, this review will compliment others by providing a big picture look at each major imaging modality and cancer sites as well as discuss the future potential and limitations of radiomics.

2. Workflow of Radiomics

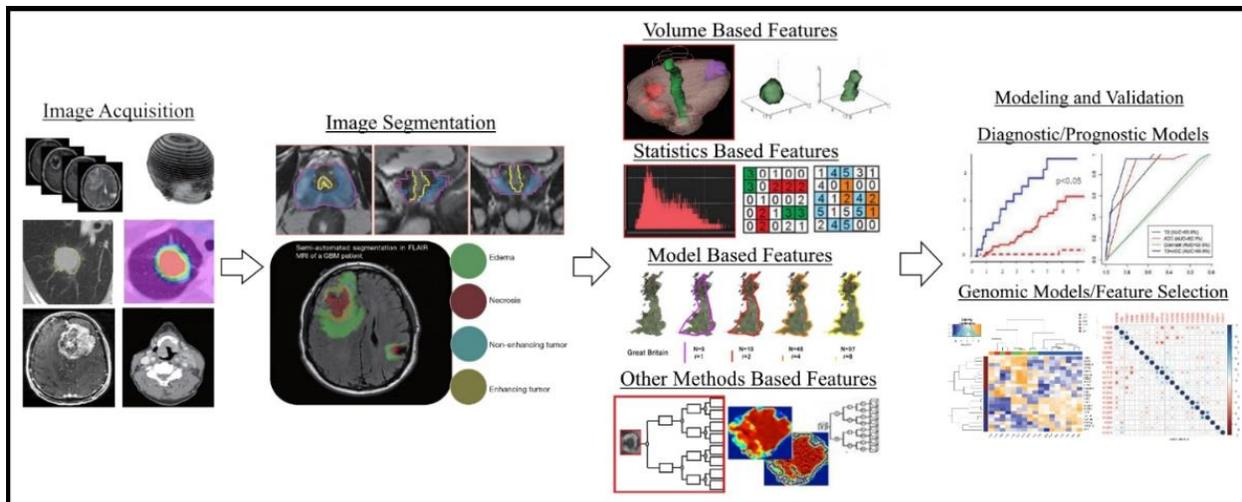

Figure 1. The workflow of Radiomics. The key components of the radiomic workflow is shown: Image acquisition and segmentation, feature extraction and analysis, and model testing and validation.

Current treatment decisions are based on a wide variety of traditional diagnostic tests. In recent years, radiomics has gained ground as a method in which one can predict and associate clinical outcomes of many patients with cancers like glioblastoma multiforme (GBM) (7), breast cancer (8), renal cell cancer (9), and head and neck cancer (10). Any medical image can be used to derive radiological features and associate them with clinical value like disease diagnosis, progression, and overall survival. Simply put, radiomics is an advanced computational identification, diagnosis, and prediction of patient response through medical images. As such, it has three key components: 1) image, 2) analysis, and 3) validation. These components are fundamental to the workflow of radiomics (Figure 1) and are complex processes that involve many different parts.

2.1 Imaging

Non-invasive medical imaging, like CT, MRI, PET, US, allows healthcare professionals to interrogate the image volume for any irregularities like tumors. Each modality has its advantages such as PET's ability to track glucose metabolism through radio-tracer uptake, MRI's ability to discriminate various tissue and image tissue function through various pulse sequences, and CT's asset in having electron density

information for radiation therapy and dose calculations. To exploit these advantages and extract the most amount of relevant information, appropriate images are required for radiomic analysis.

Broadly speaking, the imaging component of radiomics can be separated into two parts: 1) image acquisition and 2) image segmentation (11). Images are acquired through various physical processes, detection parameters, and reconstruction algorithms to create a two or three dimensional patient image. Then the image is segmented into the regions or volumes of interest to focus on the cancerous areas as well as cut down on computational workload.

2.2 Analysis

Once the image acquisition and segmentation is applied to an initial patient data set, also called the training set, it is then analyzed through different algorithms for features of statistical significance. The goal of radiomic analysis is to find unique radiomic features or groups of features, called a signature, for various sites, malignancies, and outcomes to allow a semi-automatic or automatic approach to more informed clinical decisions. These analytical methods often describe the image in a way humans can't and allows algorithms to "mine" for data that may be correlated with clinical value. Methods can vary from histogram-based first order, co-occurrence-based second order, to matrix-based higher order texture analysis for MRI (12) and ultrasound (13). Texture analyses have been shown to predict chemotherapy response in non-small cell lung cancer (NSCLC) (14), differentiate prostate cancer by Gleason score (15), and show prognostic power in GBM (16). These features and signatures can be applied to even more detailed clinical applications such as tumor heterogeneity in glioblastomas (17) and tumor phenotype information (18, 19).

2.3 Validation

Once a feature or signature has been extracted from an image, it must be validated with another cohort, called a validation set, which is distinct from the original training set. The constant testing and retesting allows the researcher to strip away the redundant, poorly performing, or unstable features to get the best features that correlate with specific clinical parameters such as patient prognosis or tumor response to treatment as demonstrated in oropharyngeal, colorectal, and lung cancers (19-22).

3. Review of Radiomics by Modality

This paper summarizes various features into 4 categories as shown in Table 1: volume-based descriptors (C1), statistics based descriptors (C2), model based descriptors (C3), and other descriptors (C4). Volume based descriptors are features regarding the physical tumor size, shape, location, etc. Statistics based descriptors are varying orders of statistical outputs that describe the image such as 1st order (C2a) statistics (comparing the pixel individually) like mean, standard deviation, kurtosis, skewness, etc.; 2nd order (C2b) statistics (comparing pairs of pixels) like contrast, entropy, inertia, homogeneity, etc.; and higher order (C2c) statistics (comparing multiple pixels) like grey-level run length matrices. Model based descriptors are features derived from models, like fractal models, that describe an image (23) consistent with tumor progression. Finally, other method based descriptors are features derived from some processing of the raw or reconstructed imaging data like Nagakami parameters in ultrasound (24, 25) or Gabor filters (26).

Table 1. Radiomics feature categories

Category	Name	Descriptors and examples
C1	Volume-based	Tumor size, shape, location, etc.
C2	Statistics-based	
C2a	1 st order statistics	Mean, median, standard deviation, kurtosis, skewness, quartiles, min/max, etc.
C2b	2 nd order statistics	Contrast, energy, entropy, correlation, inertia, cluster prominence, cluster shade, homogeneity, dissimilarity, etc.
C2c	Higher order statistics	Grey-level run length matrices, grey-level size zone matrices, neighborhood gray-tone difference matrices, etc.
C3	Model-based	Fractal analysis
C4	Other methods	Wavelets, Gabor transform, Nakagami parameters, contourlet, etc.
C5	Signatures	Four or more features used together or separately

Radiomics has become a hot topic in recent years. As seen in Fig. 1, over 78% of the papers with the radiomic features outlined in Table 1, were published in the last 5 years, from 2012 to 2016. This may be a response to the increased interest in personalized medicine, enhanced computing power, and large databases to extract information from. A list of papers containing the features in Table 1 is sorted by modality in Table 2 and their distribution by modality is summarized in Figure 2a and 2b. When assessing these papers as a whole, the big three modalities of CT, MRI, and PET account for 74% of the papers published. Additionally, 56% are focused on three specific sites: brain, head and neck, and lung which are strongly associated with MRI, PET, and CT respectively. Overall, statistics based features usually referred to as texture features, C2a, C2b, and C2c, by far are the most common while the use of signatures have become more common with about 73% of papers using signatures being published in the last 2 years, 2015 and 2016.

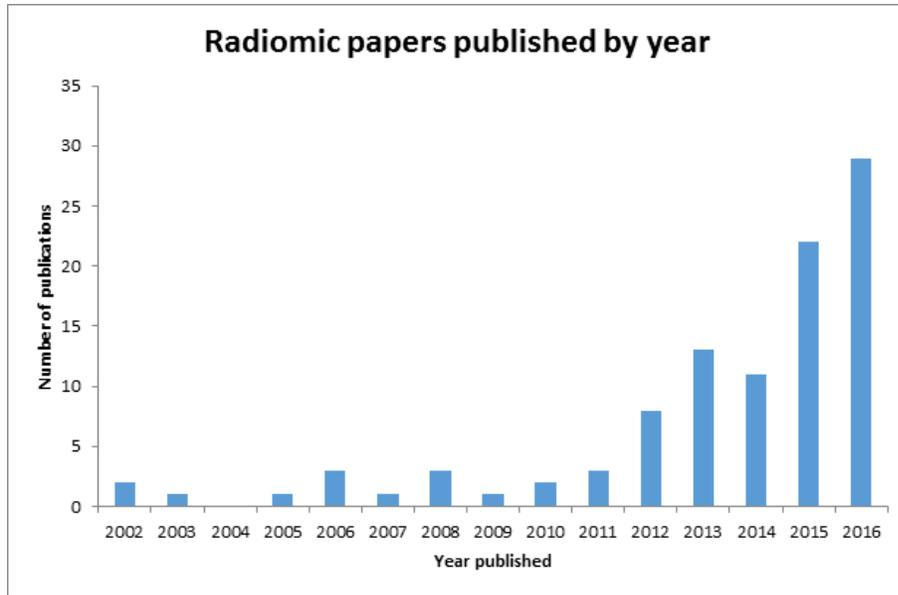

Figure 2. The number of radiomic study publications by year of publication.

Table 2. List of Radiomic Feature Categories by Modality.

Modality	Author	Year	General Site	Specific Cancer/Disease	Feature Category
4DCT	Fave	2017	Lung	NSCLC	Signature
CBCT	Fave	2015	Lung	NSCLC	C2
CE-CT	Li	2014	Liver	Hepatocellular carcinoma	C1 and C4
CE-CT	Petkovska	2006	Lung		C2a
CT	Aerts	2014	Head and Neck /Lung		Signature
CT	Aerts	2016	Lung	NSCLC	C2b
CT	Balagurunathan	2014	Lung	NSCLC	C1
CT	Balagurunathan	2014	Lung	NSCLC	C2c
CT	Coroller	2015	Lung	NSCLC	Signature
CT	Cunliffe	2015	Lung	Radiation pneumonitis	Signature
CT	Fave	2015	Lung	NSCLC	C2a and C2b
CT	Ganeshan	2010	Lung	NSCLC	C2
CT	Goh	2011	Kidneys	Renal Cell	C2
CT	Hayano	2016	Lung	NSCLC	C1 and C2b
CT	Huynh	2016	Lung	NSCLC	C1, C2c, and C4
CT	Huynh	2016	Lung	NSCLC	Signature
CT	Kido	2002	Lung		C3

CT	Kim	2005	Liver	Hepatocellular carcinoma	C2b
CT	Leijenaar	2015	Head and Neck	Oropharyngeal	Signature
CT	Liang	2016	Colorectal		Signature
CT	McNitt-Gray	1999	Lung		C2b
CT	Parmar	2015	Head and Neck /Lung		Signature
CT	Permeth	2016	Pancreas	Pancreatic intraductal papillary mucinous neoplasms	Signature
CT	Rao	2016	Colorectal	Liver Metastasis	C2
CT	Tateishi	2002	Lung		C2a
CT	Tian	2015	Soft Tissue Sarcoma		C2
CT	Way	2006	Lung		Signature
CT	Yamamoto	2014	Lung	NSCLC	Signature
CT	Yip	2015	Head and Neck	Esophageal	C2a and C2b
CT (DECT)	Choi	2016	Lung	NSCLC	C1, C2a, and C2b
CT/MRI	Prasanna	2016	Multiple		C2c
DCE-MRI	Johansen	2009	Breast		C2a
DCE-MRI	Peng	2013	Brain		C2b
DCE-MRI	Shukla	2012	Head and Neck		C2b
DW-MRI	King	2013	Head and Neck	Squamous cell carcinoma	C2a
Light microscopy	Colen	2016	Brain	CNS	Signature
MRI	Baek	2012	Brain	Glioblastoma multiforme	C2a
MRI	Cameron	2016	Prostate		Signature
MRI	Coroller	2016	Brain	Meningioma	Signature
MRI	Diehn	2008	Brain	Glioblastoma multiforme	C1
MRI	Ellingson	2013	Brain	Glioblastoma multiforme	C1
MRI	Ginsburg	2016	Prostate		C2 and C4
MRI	Gnep	2017	Prostate		C2b
MRI	Gutman	2015	Brain	Glioblastoma multiforme	C1
MRI	Khalvati	2015	Prostate		Signature
MRI	Kickingerede	2016	Brain	Glioblastoma multiforme	Signature
MRI	Kjaer	1995	Brain		C2
MRI	Lerski	1993	Brain		C2
MRI	Li	2016	Breast		C1 and C2b
MRI	Lopez	2016	Brain	Glioblastoma	C1

				multiforme	
MRI	Mahmoud-Ghoneim	2003	Brain		C2
MRI	Naeini	2013	Brain	Glioblastoma multiforme	C1
MRI	Nie	2008	Breast		C1, C2a, and C2b
MRI	Nie	2016	Rectum	Rectal Cancer	C2b
MRI	Obeid	2016	Breast	Adipokines (fat specific cytokines)	C2a
MRI	Prasanna	2016	Brain	Glioblastoma multiforme	C2b
MRI	Rios Velazquez	2016	Breast		C1 and C2b
MRI	van den Burg	2016	Ear	Meniere's Disease	Signature
MRI	Wang	2015	Breast	Parenchyma of the breast	C2a
MRI	Grossmann	2016	Brain	Glioblastoma multiforme	C2c
MRI (Diffusion)	Foroutan	2013	Bone		C2a
PET	Brooks	2014	Cervical		C1
PET	Cheng	2015	Head and Neck	Oropharyngeal	C4
PET	Cook	2013	Lung	NSCLC	C2b
PET	Dong	2013	Head and Neck	Esophageal	C2a and C2b
PET	Doumou	2015	Head and Neck	Esophageal	C2b
PET	Eary	2008	Sarcoma		C2b
PET	Galavis	2010	Multiple	Adrenal gland carcinoma, lung, epiglottis, and esophagus cancer	C2b and C2c
PET	Grootjans	2016	Lung		C2c
PET	Haberkorn	1994	Animal Study*	Spontaneous Mammary fibroadenoma, chemically-induced mammary adenocarcinoma and dunning prostate adenocarcinoma	C2a
PET	Hatt	2013	Head and Neck	Esophageal	C2b and C2c
PET	Hatt	2015	Multiple		C1 and C2b
PET	Henriksson	2007	Animal Study*	Head and neck squamous cell carcinoma	C2a
PET	Higashi	1993	Adenocarcinoma		C2a
PET	Higgins	2012	Head and Neck		C2a
PET	Leijenaar	2013	Lung	NSCLC	Signature
PET	Mu	2015	Cervical		C2c

PET	Nair	2012	Lung	NSCLC	C2a
PET	Nyflot	2015	Phantom*		C2c
PET	Orlhac	2014	Multiple	Metastatic colorectal cancer, non-small cell lung cancer, and breast cancer.	C2a
PET	Rahmim	2016	Multi	Oropharyngeal and pancreatic	C2
PET	Rizk	2006	Head and Neck	Esophageal	C2a
PET	Tixier	2011	Head and Neck	Esophageal	C2b
PET	Tixier	2012	Head and Neck	Esophageal	C2b
PET	Tixier	2014	Lung	NSCLC	C2
PET	Yang	2015	Cervical		C2b and C2c
PET	Yip	2016	Head and Neck	Esophageal	C2b and C2c
PET/CT	Coroller	2016	Lung	NSCLC	Signature
PET/CT	Cortes-Rodicio	2016	Liver		C2c
PET/CT	Hatt	2011	Lung	NSCLC	C1 and C2b
PET/MRI	Antunes	2016	Kidneys	Renal Cell	C2a
PET/MRI	Vallieres	2015	Lung	Soft tissue sarcomas	Signature
PET /PET-CT	Didierlaurent	2012	*N/A		C2a
PET /PET-CT	Tan	2013	Head and Neck	Esophageal	C2a and C2b
PET-CT	Bundschuh	2014	Rectum	Rectal Cancer	C2
PET-CT	Cheng	2013	Head and Neck	Oropharyngeal	C2b
PET-CT	Xu	2014	Bone and soft tissue	Malignant and benign	C2b
PET-CT	Yang	2013	Cervical		C2
PET-CT /4DPET	Huang	2013	Head and Neck /Lung		C2a
PET-CT /DCE-CT	Tixier	2014	Colorectal		C2b
SPECT/CT	Bowen	2016	Liver	Hepatocellular carcinoma	C1
US	Yang	2014	Head and Neck		C4
US	Yang	2015	Head and Neck		C4
US	Yang	2012	Head and Neck		C2a
US	Yang	2012	Head and Neck		C2b
US	Zhang	2015	Breast		C4
US	Zhang	2015	Breast		C4
US	Zhang	2017	Breast		C4

*non-human studies

3.1 Computed Tomography

Computed tomography (CT) scan is the most common medical imaging modality in cancer therapy. It is used as a diagnostic tool for tumor assessment, treatment planning, dose calculations, as well as a quality assurance of patient position before treatment. The near-universal use of CT scans for patients undergoing cancer treatments is a tremendous asset for the field of radiomics. The wealth of CT data available for analysis as well as the ease of application makes radiomic analysis of CT images desirable. A review of the literature shows that out of all cancer sites, lung cancer utilizes CT imaging the most.

One of the earliest papers published for the use of radiomics in lung cancer was in 1999. McNitt-Gray et. al. (27), showed that two different statistical features, correlation and difference entropy, were able to differentiate between benign and malignant solitary pulmonary nodules consistently. Other studies have supported the ability to use radiomic features to differentiate pulmonary nodules through different contrast enhancement features (28) and fractal analysis (29, 30). The Kido *et. al* paper suggested that through binary and gray scale fractal dimension calculations it may be possible to differentiate between benign and malignant pulmonary nodules as well as adenocarcinomas from squamous cell carcinomas. Fractal analysis has also been used in a hepatocellular carcinoma study where patients with favorable progression-free survival (PFS) showed lower fractal dimension on anterior-posterior (AP) contrast enhanced CT (CE-CT) images of patients treated with sunitinib, a receptor tyrosine kinase inhibitor commonly used for the treatment of renal cell carcinoma, gastrointestinal stromal tumors, and pancreatic neuroendocrine tumors (30). Differentiation between other malignant and benign tumors such as intraductal papillary mucinous neoplasms (IPMN) is also possible through CT feature analysis (31).

The ability to distinguish benign and malignant tumors are important for pre-treatment assessments but for patients already undergoing therapy, identifying genomic phenotypes and their response to therapy is even more important for personalized and effective treatments. If the status of

genomic mutations like vascular endothelial growth factor (VEGF), anaplastic lymphoma kinase (ALK), and epidermal growth factor receptor (EGFR) are known before or during treatment, the therapy can be intensified or deintensified to address those mutations specifically for better patient outcome and reduced morbidity. It has been demonstrated such identifications are viable and one study showed that high maximum attenuation values of dynamic CT scans are indicative of VEGF mutations and increased microvessel density before treatment (32). However, some mutations, ALK-rearranged (ALK+) and EGFR, are revealed by comparing pre and early/mid crizotinib and gefitinib, ALK and EGFR inhibitor respectively, treatment image features (33, 34). The changes in three features: central tumor location, absence of a pleural tail, and large a pleural effusion were strongly associated with ALK+ status and are highly discriminatory in patients under the age of 60 and those with operable disease i.e. stage IIIA or lower (33). Renal cell gene mutation analysis is in its preliminary stages but von Hippel-Lindau tumor suppressor (VHL), lysine (K)-specific demethylase 5C (KDM5C), BRCA1-associated protein 1 (BAP1), SET domain containing 2 (SETD2), and polybromo 1 (PBRM1) have all been associated with tumor features like tumor margins, nodular tumor enhancement, and gross appearance of intratumoral vascularity (35).

If mid-treatment adjustments are not viable or likely, accurate patient prognosis becomes even more important. Conventional features such as tumor volume and diameter have been used as prognostic indicators of overall survival (OS) for lung cancer but radiomic features offer more prognostic features in addition to OS. For example, run-length gray-level non-uniformity, Laplace of Gaussian (LoG) run low gray level short run emphasis, and stats median were all statistically significant features for patient survival, while features like wavelet LLH, a wavelet transform sequence involving low, low then high pass filters with down sampling applied to different dimensions of the data, stats range were associated with distant metastasis (DM), and other features were associated with locoregional recurrence (LRR) (20, 36-38). Similarly, in esophageal cancer, tumor texture became more homogeneous

after neoadjuvant chemotherapy treatment with a significant decrease in entropy and increase in uniformity features (39).

3.2 Positron Emission Tomography

Positron emission tomography (PET) imaging is often used in cancer to survey the metabolic functions of tumors. The significant difference between PET and other imaging modalities is that the radiation originates from the patient through the absorption of radionuclides in the body. One of the most common radiotracer used in PET imaging is fludeoxyglucose (FDG) (40) as a glucose analog. Many cancers, due to their aggressive growth and irregular vasculature, have hypoxic areas that are associated with the reliance on glucose for energy (41). This relationship is further strengthened by the results of a study showing that FDG uptake value derived metagene features were the most prognostic in resected non-small cell lung cancer (42).

In retrospective studies of esophageal cancer patients, high mean standard uptake value (SUV_{mean}) and maximum standard uptake value (SUV_{max}) were associated with poor disease-free survival (DFS) for patients treated with radiation therapy and lower three-year survival rate for patients that underwent surgical resection of the tumor respectively (43, 44). While SUV values have predictive powers on patient outcome, the correlation of standard TNM staging methods with SUV_{max} and tumor heterogeneity features, entropy and energy, show that radiomic features can compete with current prognostic models and predict non-response, partial-response, and complete-response to therapy with textural features having higher sensitivity than any SUV features (45, 46).

Furthermore, it has been demonstrated with esophageal cancer patients undergoing chemotherapy that temporal changes in second and higher order statistical features had better correlation with pathological response and overall survival than SUV features (46). Similarly, lower coarseness, high contrast and busyness, total lesion glycolysis, and high-intensity emphasis showed

better patient outcomes in NSCLC patients (14, 47). Additionally, a regional heterogeneity feature, zone-size nonuniformity (ZSNU), was identified as an independent predictor of progression-free survival (PFS) and disease-specific survival (DSS) in oropharyngeal squamous cell carcinomas (48). Their risk stratification system performed better when ZSNU was combined with other prognostic parameters, total lesion glycolysis and uniformity, a local texture parameter. This suggests that textural features, second and higher order statistical features, describing tumor heterogeneity can provide more prognostic power than just first order SUV features.

3.3 Magnetic Resonance Imaging

Magnetic resonance imaging (MRI) can be used for both functional imaging like PET as well as anatomic imaging like CT with the additional benefit of not using ionizing radiation. It has its disadvantages that will be discussed later but one of its advantages over CT is its ability to differentiate tissue types especially in cases of brain cancer where CT scans would have difficulty in identifying tumors within the brain. This advantage of MRIs allow for the use of conventional features like volume in the brain where MRI-derived volumetric features are significantly associated with and are predictive of several cancer-relevant, drug-targetable DNA mutations in glioblastoma as well as the differentiation between mesenchymal (MES) glioblastoma (GBM) and non-MES GBM (49, 50).

This ability to discriminate between tissue and the use of radiomic features allow for advanced identification of tumors and their characteristics. Compared to conventional image analysis, 3D texture analysis approaches allow better discrimination between necrosis and edema versus solid tumor increasing the specificity and sensitivity of brain tumor characterization (51). Tumor differentiation through feature analysis has been observed as early as 1995 in mutual comparison of all tumor types with even specific tumor being successful in certain cases (52). In addition, multigene assay recurrence scores, pathologic response, and semantic features were all significantly associated with radiomic

features in brain, breast, and prostate cancers with multi-parametric (MP) MRI feature models excelling in identifying tumors and predicting pathologic response than conventional models (53-57). Tumor contrast enhancement and mass effect also predicted the activation of specific hypoxia and proliferation gene expression programs respectively and showed that the phenotypic expression of these genes have multiple foci for GBMs and are related to significantly shorter survival (58).

Tumor heterogeneity, especially in MRIs continues to be an important factor in determining patient prognosis. Papers have discussed that various MRI derived features and values such as maximum full width at half maximum (mFWHM), entropy, metabolic tumor volumes (MTV), can allow for the identification of tumor heterogeneity in multiple breast and brain cancer types (59-61). The identification of heterogeneity features and others allow for prognostic evaluations to take place. For brain cancer, a subset of ten radiomic peritumoral brain zone (PBZ) MRI features and the histogram pattern of normalized cerebral blood volume were found to be predictive of survival as compared to other features such as enhancing tumours, necrotic regions, known clinical factors, and percent change of skewness or kurtosis (62, 63). For stage IV head-and-neck-squamous-cell-carcinoma (HNSCC) patients with nodal metastases K-trans, a measure of permeability or blood flow, was the strongest predictor of progression-free survival (PFS) and overall survival (OS) (64) while T2w MRI Haralick features were strongly associated with biochemical recurrence following prostate cancer radiotherapy (65). In T2-weighted MRIs of prostate cancer, two textural features, contrast and homogeneity, were compared to the classic apparent diffusion coefficient (ADC) metric and were found to be better predictors of Gleason scores indicative of poorer patient prognosis (66). Additionally, it has been demonstrated in Viswanath et. al. (67) that central gland and peripheral zone prostate tumors have significantly different radiomic signatures alluding to the necessity of using tumor specific features for any classification or prediction problem.

While baseline or pre-treatment prognosis is important, identifying treatment response will quickly become the future of personalized medicine. It's been shown that intratreatment features, like percent change in ADC, change in skewness or kurtosis, large area emphasis, and relative signal intensity AUC, have high potential to predict treatment response in patients with HNSCC, brain cancer, and breast cancer (68-70).

3.4 Other modalities

Radiomics is the extraction and association of image features with patient data. With multi-modality methods, the density of information that can be mined increases thus allowing a more thorough analysis of the data presented. PET/CT is one common method where blood flow visualization with DCE-CT was significantly associated with FDG-PET metabolically active volume and uptake heterogeneity for patients with stage 3/4 colorectal tumors (71). Similarly, four features extracted from CT and one from PET were significantly prognostic of distant metastases in NSCLC, the latter of which was also the most prognostic (72). This was supported by a study showing that texture features extracted from fused scans significantly outperformed those from separate scans in terms of lung metastases prediction estimates in PET/MRI images, the best performance being a combination of four texture features extracted from FDG-PET/T1 and FDG-PET/T2FS scans (11). Finally, one feature, co-occurrence of Local Anisotropic Gradient Orientations (CoLIAGe), could be applied to different situations and modalities: differentiation between radiation necrosis vs recurrent tumors in T1w MRI, different molecular sub-types of breast cancer in DCE-MRI, and NSCLC vs benign fungal infection on CT (73).

Another way to increase the information available for analysis is getting temporal information. The big hurdles for this are the increased radiation dose to patients with additional PET or CT images and cost for MRIs. A method to circumvent these obstacles is to use cone beam CT (CBCT). CBCT is a commonly imaging modality used before each fraction of radiation treatment as a tool to check patient

positioning. Usually the boney anatomy is used to align the patient and does not require nearly as much radiation as diagnostic images. The low dose and imaging frequency of CBCT make it an ideal candidate to acquire temporal information from despite its poor quality. Fave, Mackin (74) demonstrated that even with the large noise and poor image quality of CBCT images, radiomic features can be extracted from them as long as certain conditions are met. These conditions include: using consistent imaging protocols, relative differences of features, and limiting the patient set to those with less than 1cm of tumor motion. The changes in radiomic features after therapy or delta radioimcs will be discussed later in this review.

For superficial tumors, ultrasound imaging is available and should be considered for radiomic analysis for its quick and non-ionizing properties. It has been demonstrated that an ultrasound signature like gray-level co-occurrence matrix could differentiate radiation induced damage; and an ultrasound method called Nakagami parameters, allows a differentiation between normal and post radiation induced parotid glands and neck fibrosis (24, 25, 75). In addition, sonoelastography, the interrogation of elastic properties of tissue using ultrasound, has been explored as a tool for breast cancer and thyroid malignancy identification (76-78). The radiomics approach was applied to both strain and shear-wave elastography in Zhang et. al. 2017 (78) and Zhang et. al. 2015 (76) respectively and the 2017 paper coined the term sonoelastomics. Both papers demonstrated that radiomic features derived from sonoelastographic images can achieve high AUC, accuracy, sensitivity, and specificity in differentiating breast tumors. The authors go on to suggest that like the recent trend of radiomics, radiomic features in elastography should be applied to predicting normal tissue toxicity and early treatment response.

4. Potential applications of Radiomics in Radiation Therapy

The use of radiomics to objectively and quantitatively describe tumors in medical imaging has many potential uses in advancing cancer radiation therapy. It's been demonstrated in this review that

radiomic features are valuable and objective sources of information that allow for accurate diagnosis and prediction of patient outcomes. To help further develop the field of radiomics and integrate it to standard of care, many groups have been streamlining the process with automatic segmentation, machine learning, and other novel methods. Simultaneously, other groups have been applying the radiomic process in different modalities and methods such as sonoelastomics, radiomic features extracted from ultrasounds, and delta radiomics, observing the change in radiomic features over time. In short, radiomics would positively impact radiation therapy in three main areas: 1) Reducing disease segmentation time; 2) Reducing disease classification time and providing additional information about the disease classification; and 3) Predicting patient survival curves and normal tissue toxicity.

Automatic segmentation would be useful in clinical oncology in two ways: 1) it would be an objective, reproducible, and standardizable method of finding a region of interest than the subjective human segmentation methods and 2) it would significantly reduce physician disease segmentation time. In CT alone there have been results suggesting that automatic or semi-automatic segmentation methods are as accurate and more stable than manual contouring that yields more reproducible imaging descriptors throughout multiple sites (79-81). Methods like fuzzy locally adaptive Bayesian (FLAB) segmentation are promising automatic segmentation methods (82) that may help in developing computer aided detection (CAD) systems. CAD systems have been successfully tested on lung nodules (83) and are expected to be able to identify many other sites. These radiomic feature based systems complement the qualitative and semi-quantitative radiologists' annotations demonstrating a symbiotic relationship between semantic features and textural features (84). The CAD approach can be applied infields: better assessing cancer risk through more accurate identification of the site and lowering false-positive detection rates (85). One present CAD method involves using texture analysis to analyze the distribution and heterogeneity of SUV and CT values for malignant and benign bone and soft-tissue lesions for improved differential diagnosis on (18)F-FDG PET/CT images (86). These automatic

segmentation methods, when trained properly with applicable features, performed admirably with speeds up to 1.54 seconds per slice, about 10-30 seconds per patient, in brain gliomas; significantly faster than manual segmentation methods (87).

These automatic methods require complex algorithms to solve difficult problems and machine learning approaches are becoming more involved as computational power becomes increasingly more powerful and affordable. An example of an ambitious, fully automatic project evaluates the potential of Rad-TRaP framework that comprises three distinct modules: 1: a module for radiomics based detection of PCa lesions on mpMRI via a feature enabled machine learning classifier, 2: a multi-modal deformable co-registration scheme to map tissue, organ, and delineated target volumes from MRI onto CT, 3: generation of a radiomics based dose plan on MRI for brachytherapy and on CT for EBRT using the target delineations transferred from the MRI to the CT (88). This framework could potentially handle a patient from diagnosis to treatment planning and would speed up the pre-treatment process significantly. However, due to the high learning curve of using machine learning in a clinical setting, there are many barriers to the clinicians adopting it quickly. These barriers could be overcome by understanding the primary principles of machine learning (ML) in a clinical setting as outlined in Kang et. al. (89). These primary principles of ML are: 1) data or feature source, dosimetric and non-dosimetric information; 2) supervised or non-supervised feature selection; 3) the ML method used, whether it be random forests, linear regressions, or neural networks; 4) cross-validation methods to generalize the model; 5) testing the generalized model with external data; and 6) comparing with different established models, frameworks to show improvements against the current standard. These principles will allow the clinicians to understand ML at a basic level for discussion and introduction into the clinic. While the clinician's knowledge to apply machine learning methods is important, another limiting factor becomes the library of useful data for the application. A large and detailed library of clinical and non-clinical data would be required for a ML system to work effectively. However, this may not be the case for many

studies and could be rectified with the use of either rapid or transfer machine learning methods where both methods use a smaller datasets as a seed to extrapolate and solve the identification, classification, and prediction problems (90) (91).

Some novel methods of extracting radiomic information that could be processed through machine learning include using the surrounding tissue to identify tumors like the heterogeneity of background parenchymal enhancement to identify triple-negative breast cancers (92) or the peritumoral fat to correlate pathologically involved axillary nodes (93). Other methods include using radiographic atlases of specific cancer phenotypes to provide insight into niche locations for cancer cells of origin (94). Another possible method is extracting features from novel imaging modalities and radiotracers. Novel modalities like light microscopy can provide a bridge between imaging features and tumor microenvironment (95). Others include the use of novel tracers like 3, 4-dihydroxy-6-(18)F-fluoro-L-phenylalanine ((18)F-FDOPA) to extract features that rely on unique tracer pathways. 18F-FDOPA image analysis has been shown to predict low grade glioma recurrences and look promising as an alternative radiotracer (96, 97).

One of the most important issues in cancer therapy is predicting treatment response in terms of normal tissue toxicity. It is common to build treatment risk models through clinical data, dosimetric evaluation, and semantic image features. Recently, a paper (98) has used clinical, dosimetric, and image based features to build a classification model for normal tissue toxicity. This paper approached the problem of radiation induced shrinkage of parotid glands and the associated long term xerostomia, dryness of the mouth, with machine learning to predict the at-risk patients. This group used a Likelihood-Fuzzy Analysis method that allows the management of heterogeneous variables as well as missing data on a cohort of head and neck cancer patients that underwent radiotherapy. This method allowed the combination of various sources of information: clinical, dosimetric, and radiomic data, to create a classification model predicting the risk of parotid gland shrinkage and 12-month xerostomia. It

concluded that while known predictors of normal tissue toxicity were verified, radiomic feature-based models were the best performing.

Predictive models are great for pre-treatment risk analysis but once treatment has ended, it is difficult to characterize the extent of the radiation induced damage due to the discrepancies in physician-based and patient-based assessments. Two papers (25, 99) have suggested two ultrasound based methods: gray-level co-occurrence matrix (GLCM) features and Nakagami parameters respectively, to objectively identify the extent of radiation induced fibrosis. GLCM features were used on the basis that normal parotid glands exhibit homogeneous echotexture while radiation induced parotid glands exhibit heterogeneous echotexture. Nakagami parameters are images created from specific statistical distributions, parameters, of the raw ultrasound signals to highlight the underlying tissue structure. Both studies showed significant differences in the ultrasound GLCM features and Nakagami parameters between normal and post-therapy parotid glands representing radiation induced fibrosis.

Most of the current literature has been about predicting clinical endpoints, usually overall survival or normal tissue toxicity, from pre-clinical information. However, recent papers have suggested and explored the concept of delta radiomics. Delta radiomics is a concept coined early 2016 observing that the change in radiomic features during treatment may have information about early chemotherapy treatment response for NSCLC (34, 100). Before it was coined in 2016, other papers have already explored the changes in radiomic features before and after treatment for metastatic renal cell cancer, colorectal liver metastases, and radiation pneumonitis (101-103). Two of those papers, (101, 102), concluded that the changes in two features: entropy and uniformity, representing texture irregularity and homogeneity respectively, were better at treatment response evaluation than the Response Evaluation Criteria In Solid Tumors (RECIST) standard. The other paper, (103), found 12 textural features changed significantly for patients with radiation pneumonitis (RP) grade 2 or above; five of which were

significant for grade 3 RP or above. The results suggest that delta radiomics could allow for stratification models for different grades of RP.

The development of delta radiomics in recent years is exemplified by two papers. The first, Aerts, Grossmann (34), was a retrospective pilot study to see if radiomic features could identify gefitinib responders, patients with EGFR mutations, in NSCLC patients. The study compared features from pre-treatment and post three-week treatment to see which features or the change in features was the most predictive of EGFR mutation. From the 183 features extracted from both images, only pre-treatment Laws-Energy 10 and delta volume, maximum diameter, and Gabor Energy features were significantly associated with mutation status. Physical tumor features like volume and maximum diameter have been historically correlated with overall survival, metastasis status, and now mutation status; they may not be an early response feature. However, Laws-Energy 10 and delta Gabor Energy has the potential to add predictive value to the current models of treatment response and may be seen earlier than current indicators. Expanding on this pilot study (104) used delta radiomic features from weekly 4DCT images to interrogate the effectiveness of the delta features. The study concluded that while the selected radiomic features changed significantly on a dose or fraction basis, delta radiomic features did not add significant value to pre-treatment feature models. Some possible cause for the low impact of delta radiomic features are: delta feature selection and model building. The delta features were initially selected from those that had some prognostic value in pre-treatment images and the delta radiomics model was built by adding to other models. This may have culled features that are not prognostic in one image but are prognostic in their changes along treatments and may have reduced the impact of a purely delta radiomics prognostic model. There are many implications which will be discussed later.

Additionally, a group has shown that radiomic features are promising in differentiating patients with and without Meniere's disease (MD), a disorder of the inner ear that can cause vertigo, tinnitus,

and hearing loss (105) which could mean that radiomic features could be identified for other diseases and conditions with previously hidden phenotypic patterns.

5. Challenges of radiomics

Although there are many applications of radiomics, there are also many challenges to it. Most of these challenges are based on the quality of the image data that may be inherent in the modality itself such as the poor resolution of PET images or the lack of standardization of imaging techniques, parameters, and models that vary from institution to institution. These differences can include: device specifications between brands and models, image acquisition parameters such as image resolution, slice thickness, timing of contrast agent use, etc.; and volume segmentation methods. The effects of different imaging protocols, devices, and parameters are not fully understood and may introduce unknown errors that reduce the validity of the correlations derived from radiomic analysis and many studies (106-108) have called for more research into feature robustness. While these standardization problems could be addressed using robust ML models like neural networks (108) and/or robust features like co-occurrence matrix and histogram features (106, 107), the authors believe that a communal effort in creating, testing, and identifying robust radiomic features across machines, models, protocols, and parameters are necessary for the acceleration of radiomic input in the clinical setting.

For all modalities, segmentation is essential to the radiomics process as the systems and algorithms will only look at the regions of interest outlined. However, inter-observer variability depends significantly on the institutions' protocols, observer preference, and requires a significant time commitment for quality segmentation. For example, the common process of using various thresholding can affect segmentation especially in those modalities with low resolution and/or high noise (109-111). The significant variability insists consistency measures, introducing the need for semi- or automatic segmentation processes as mentioned in section 4. When compared to manual segmentation, a semi-

automatic segmentation using 3D slicer, image analysis software with interactive segmentation, improved feature quantification reproducibility and robustness (80). Fully automatic segmentation methods are available, like one mentioned in Zhang et. al. (112) that used a random forest classifiers to segment a background and four tumor regions to extract features from them.

In CT, peak tube voltage, tube current, voxel size, image discretization, Hounsfield unit threshold, contrast enhancement, slice thickness, and convolution kernel are among the most basic parameters that affect radiomic features (113-115). These parameters should be standardized for consistent radiomic analysis across institutions and protocols within reason as some parameters such as peak tube voltage are more robust to variability than tube current (115). Along with those basic parameters, there are a few more parameters that can affect radiomic features such as average intensity projection (AIP), free breathing (FB), and end-of-exhale-phase where AIP images contained more DM features than the rest (115, 116). While features can vary, many features like filtered entropy and uniformity are robust to the variation in breathing phase and averaged sets that suggest their strong representation of the tumor (115). Similarly, respiratory gated PET images reduced smearing and improved the quantitation of FDG uptake in lesions (42).

As mentioned before, because of the poor spatial resolution and high noise in PET (109), changes in discretization of image values can greatly affect the textural features (117). This was observed in (118) where grid size had a larger impact on features, like cluster shade and zone percentage, than image iteration number and FWHM. Smoothing does not affect the measurements much (119) but once again, quantization parameters have large effects on the precision of heterogeneity measurements (120). Interestingly, there seems to be a lower limit of how small a volume can be for accurate feature extraction. Tumor volumes less than 45cm^3 significantly affected intratumoral uptake heterogeneity comparisons in PET (121).

For multi-modalities like PET/CT or MRI/CT for perfusion and diffusion studies can be difficult to register due to the distortions of the volume of interest (122). An effective registration algorithm is required to minimize registration error (123). A technique using Pearson correlation has shown that instead of using mutual information and correlation ratios as metrics for cost function analysis, a weighted local Pearson coefficient improved significantly (124).

Other errors include study design errors in which type-1 errors, false positives, are too prevalent for accurate association of textural features derived from images to patient survival (125). To minimize type-1 errors, a few methods are available: Benjamini-Hochberg correction (126), bootstrap method correction (127), and if the sample is small enough, an algorithm parameterized by the variance of the spreading distribution can find features robust relative to the spread of the sample (128).

While tumor type, segmentation, modality, and study designs can affect the strength of the correlations derived from radiomic analysis and require careful observation, the quality of the extracted features should be validated to be robust and consistent across those variables. The robustness and consistency of these features can be evaluated by observing the changes due to geometric transformations of the regions of interest and variability of intensities (129). Another method of producing the most significant features is to reduce the number of redundant features through principal components analysis (PCA) along with the Rough set approach to extract the best classification features (130).

Lastly, one of the fundamental principles of the scientific method is reproducibility. However, it is difficult to reproduce results when proprietary or in-house software is used to extract feature. The differences in the software may be minor and can range from the specific names of features or the parameters in which they are pre-processed, and calculated but can have a debilitating effect on the verification of published studies. A recent review showed that there are several software available for

each part of the radiomic workflow such as 3DSlicer, MIM, itk-SNAP, LuTA, and Velocity ROI just for image segmentation each with various capabilities and differences (131).

6. Discussion

Radiomics, at most, has played an observatory role in oncology so far. The majority of the literature is based on retrospective data that yield specialized features or signatures for specific cancers. While some papers have suggested the translational ability of certain features across cancer types like lung cancer and head and neck cancer (19), there hasn't been a consolidated list of features for cancers as recommendations for future studies or indications for eventual use in clinical practice. Much of this can be attributed to the lack of standardization in extracting radiomic features. A solution may be using a centralized or universally used software platform like the Computational Environment for Radiotherapy Research (CERR) that can import, display, analyze, and create filetypes of treatment plans from different institutions and protocols for easy sharing of information (132). While CERR is a software platform for radiation treatment plans, there have been attempts like the Chang-Gung Image Texture Analysis (CGITA) (133) and MaZda (134), developed for PET and MRI respectively, that can specifically import, display, analyze, and create radiomic features. Most recently, a more general and flexible radiomics software platform, Imaging Biomarker Explorer (IBEX), has been developed at MD Anderson for various applications and aptitudes in radiomics (135).

While the field of radiomics stemmed from the diagnosis of cancers and identification of prognostic factors, there should be a shift towards clinical applications. As therapists, radiologists, and researchers the ultimate goal is to improve the quality of life and patient treatment through the application of research. Much of the published work has laid the groundwork to demonstrate the prognostic power of radiomic features as a non-invasive and repeatable interrogation method for cancers and is easily integrable to the standard of care. As mentioned in recent papers, Aerts (136) and

Fave, Zhang (104), the integration of radiomics into clinical practice depends largely on three factors: adding to the response prediction of current models, earlier treatment response identification, and standardization of radiomics starting from image acquisition to feature extraction. While radiomics is a very hot topic, the lack of standardization from imaging acquisition to the naming of features present a difficult barrier from it going to the next level. However, groups like the Quantitative Imaging Biomarker Alliance from the Radiological Society of North America and Quantitative Imaging Network are working to find and standardize optimal imaging parameters and protocols (136). Additionally, software like Imaging Biomarker Explorer (IBEX) work to create a centralized but modular radiomic software platform to allow consistent data sharing among groups and institutions (135). The ability to share, compare, and verifying the features and conclusions of studies are an important but low impact work that needs to be done.

7. Conclusion

Radiomics promises a quantitative solution to the problem of cancer therapy by improving the characterization of tumors through additional datasets and provide further insights into the diagnosis and patient care decision making process. Diseases like glioblastomas and prostate cancer that are very heterogeneous do not yield as much information as homogeneous cancers in biopsies. A non-invasive and repeatable method of interrogating the tumor volume, like medical imaging, for phenotypic information is invaluable for pre-therapy risk analysis. In addition, an advantage of radiomics is that it will not add more radiation burden to patients as it is a field that post-processes images that are part of routine standard of care.

Advances in gene sequencing, phenotypic correlation to clinical outcomes, and machine learning promises a future in which personalized medicine with high sensitivity and specificity. Addressing the limitations of radiomics is the next step in which an emphasis on gathering quality data, extracting the

most adequate features, and thorough validation is the hallmark of a good radiomic study. The assessment of radiomic data and models must be driven to be clinically validated, applicable, and universal outside of academic study. This has already been started by the recent TRIPOD (Transparent Reporting of a multivariable prediction model for Individual Prognosis Or Diagnosis) statements in which the clinical usefulness and application of prognostic or diagnostic models of an author's study are reported through a transparent checklist of a study (137). Ultimately, the goal of radiomics is to improve the standard of care by providing more information to healthcare providers in an easily understandable, efficient, and clinically relevant manner.

References

1. Stoyanova R, Takhar M, Tschudi Y, Ford JC, Solórzano G, Erho N, et al. Prostate cancer radiomics and the promise of radiogenomics. *Translational Cancer Research*. 2016;5(4):432-47.
2. Baker JA, Kornguth PJ, Soo MS, Walsh R, Mengoni P. Sonography of solid breast lesions: observer variability of lesion description and assessment. *AJR Am J Roentgenol*. 1999;172(6):1621-5.
3. Van de Steene J, Linthout N, de Mey J, Vinh-Hung V, Claassens C, Noppen M, et al. Definition of gross tumor volume in lung cancer: inter-observer variability. *Radiother Oncol*. 2002;62(1):37-49.
4. Zhang J, Liu H, Tong H, Wang S, Yang Y, Liu G, et al. Clinical Applications of Contrast-Enhanced Perfusion MRI Techniques in Gliomas: Recent Advances and Current Challenges. *Contrast Media & Molecular Imaging*. 2017;2017:7064120.
5. Valkovič L, Chmelík M, Krššák M. In-vivo(31)P-MRS of skeletal muscle and liver: A way for non-invasive assessment of their metabolism. *Analytical Biochemistry*. 2017;529:193-215.
6. Press RH, Shu HG, Shim H, Mountz JM, Kurland BF, Wahl RL, et al. The Use of Quantitative Imaging in Radiation Oncology: A Quantitative Imaging Network (QIN) Perspective. *Int J Radiat Oncol Biol Phys*. 2018.
7. Lee J, Narang S, Martinez JJ, Rao G, Rao A. Associating spatial diversity features of radiologically defined tumor habitats with epidermal growth factor receptor driver status and 12-month survival in glioblastoma: methods and preliminary investigation. *J Med Imaging (Bellingham)*. 2015;2(4):041006.
8. Yamamoto S, Maki DD, Korn RL, Kuo MD. Radiogenomic analysis of breast cancer using MRI: a preliminary study to define the landscape. *AJR Am J Roentgenol*. 2012;199(3):654-63.
9. Shinagare AB, Vikram R, Jaffe C, Akin O, Kirby J, Huang E, et al. Radiogenomics of clear cell renal cell carcinoma: preliminary findings of The Cancer Genome Atlas-Renal Cell Carcinoma (TCGA-RCC) Imaging Research Group. *Abdom Imaging*. 2015;40(6):1684-92.
10. Hatt M, Majdoub M, Vallieres M, Tixier F, Le Rest CC, Groheux D, et al. 18F-FDG PET uptake characterization through texture analysis: investigating the complementary nature of heterogeneity and functional tumor volume in a multi-cancer site patient cohort. *J Nucl Med*. 2015;56(1):38-44.
11. Kumar V, Gu Y, Basu S, Berglund A, Eschrich SA, Schabath MB, et al. Radiomics: the process and the challenges. *Magn Reson Imaging*. 2012;30(9):1234-48.
12. Bernasconi A, Antel SB, Collins DL, Bernasconi N, Olivier A, Dubeau F, et al. Texture analysis and morphological processing of magnetic resonance imaging assist detection of focal cortical dysplasia in extra-temporal partial epilepsy. *Ann Neurol*. 2001;49(6):770-5.
13. Chen DR, Chang RF, Kuo WJ, Chen MC, Huang YL. Diagnosis of breast tumors with sonographic texture analysis using wavelet transform and neural networks. *Ultrasound Med Biol*. 2002;28(10):1301-10.
14. Cook GJ, Yip C, Siddique M, Goh V, Chicklore S, Roy A, et al. Are pretreatment 18F-FDG PET tumor textural features in non-small cell lung cancer associated with response and survival after chemoradiotherapy? *J Nucl Med*. 2013;54(1):19-26.
15. Wibmer A, Hricak H, Gondo T, Matsumoto K, Veeraraghavan H, Fehr D, et al. Haralick texture analysis of prostate MRI: utility for differentiating non-cancerous prostate from prostate cancer and differentiating prostate cancers with different Gleason scores. *Eur Radiol*. 2015;25(10):2840-50.
16. Cui Y, Tha KK, Terasaka S, Yamaguchi S, Wang J, Kudo K, et al. Prognostic Imaging Biomarkers in Glioblastoma: Development and Independent Validation on the Basis of Multiregion and Quantitative Analysis of MR Images. *Radiology*. 2016;278(2):546-53.
17. Moton S, Elbanan M, Zinn PO, Colen RR. Imaging Genomics of Glioblastoma: Biology, Biomarkers, and Breakthroughs. *Top Magn Reson Imaging*. 2015;24(3):155-63.
18. Lambin P, Rios-Velazquez E, Leijenaar R, Carvalho S, van Stiphout RG, Granton P, et al. Radiomics: extracting more information from medical images using advanced feature analysis. *Eur J Cancer*. 2012;48(4):441-6.
19. Aerts HJ, Velazquez ER, Leijenaar RT, Parmar C, Grossmann P, Carvalho S, et al. Decoding tumour phenotype by noninvasive imaging using a quantitative radiomics approach. *Nat Commun*. 2014;5:4006.
20. Coroller TP, Grossmann P, Hou Y, Rios Velazquez E, Leijenaar RT, Hermann G, et al. CT-based radiomic signature predicts distant metastasis in lung adenocarcinoma. *Radiother Oncol*. 2015;114(3):345-50.

21. Leijenaar RT, Carvalho S, Hoebbers FJ, Aerts HJ, van Elmpt WJ, Huang SH, et al. External validation of a prognostic CT-based radiomic signature in oropharyngeal squamous cell carcinoma. *Acta Oncol.* 2015;54(9):1423-9.
22. Liang C, Huang Y, He L, Chen X, Ma Z, Dong D, et al. The development and validation of a CT-based radiomics signature for the preoperative discrimination of stage I-II and stage III-IV colorectal cancer. *Oncotarget.* 2016;7(21):31401-12.
23. Pentland AP. Fractal-based description of natural scenes. *IEEE Trans Pattern Anal Mach Intell.* 1984;6(6):661-74.
24. Yang X, Tridandapani S, Beitler JJ, Yu DS, Wu N, Wang Y, et al. Ultrasonic Nakagami-parameter characterization of parotid-gland injury following head-and-neck radiotherapy: a feasibility study of late toxicity. *Med Phys.* 2014;41(2):022903.
25. Yang X, Yoshida E, Cassidy RJ, Beitler JJ, Yu DS, Curran WJ, et al. Quantitative Ultrasonic Nakagami Imaging of Neck Fibrosis After Head and Neck Radiation Therapy. *Int J Radiat Oncol Biol Phys.* 2015;92(2):407-14.
26. Madabhushi A, Feldman MD, Metaxas DN, Tomaszewski J, Chute D. Automated detection of prostatic adenocarcinoma from high-resolution ex vivo MRI. *IEEE Trans Med Imaging.* 2005;24(12):1611-25.
27. McNitt-Gray MF, Hart EM, Wyckoff N, Sayre JW, Goldin JG, Aberle DR. A pattern classification approach to characterizing solitary pulmonary nodules imaged on high resolution CT: preliminary results. *Med Phys.* 1999;26(6):880-8.
28. Petkovska I, Shah SK, McNitt-Gray MF, Goldin JG, Brown MS, Kim HJ, et al. Pulmonary nodule characterization: a comparison of conventional with quantitative and visual semi-quantitative analyses using contrast enhancement maps. *Eur J Radiol.* 2006;59(2):244-52.
29. Kido S, Kuriyama K, Higashiyama M, Kasugai T, Kuroda C. Fractal analysis of small peripheral pulmonary nodules in thin-section CT: evaluation of the lung-nodule interfaces. *J Comput Assist Tomogr.* 2002;26(4):573-8.
30. Hayano K, Yoshida H, Zhu AX, Sahani DV. Fractal analysis of contrast-enhanced CT images to predict survival of patients with hepatocellular carcinoma treated with sunitinib. *Dig Dis Sci.* 2014;59(8):1996-2003.
31. Permuth JB, Choi J, Balarunathan Y, Kim J, Chen DT, Chen L, et al. Combining radiomic features with a miRNA classifier may improve prediction of malignant pathology for pancreatic intraductal papillary mucinous neoplasms. *Oncotarget.* 2016;7(52):85785-97.
32. Tateishi U, Kusumoto M, Nishihara H, Nagashima K, Morikawa T, Moriyama N. Contrast-enhanced dynamic computed tomography for the evaluation of tumor angiogenesis in patients with lung carcinoma. *Cancer.* 2002;95(4):835-42.
33. Yamamoto S, Korn RL, Oklu R, Migdal C, Gotway MB, Weiss GJ, et al. ALK molecular phenotype in non-small cell lung cancer: CT radiogenomic characterization. *Radiology.* 2014;272(2):568-76.
34. Aerts HJ, Grossmann P, Tan Y, Oxnard GG, Rizvi N, Schwartz LH, et al. Defining a Radiomic Response Phenotype: A Pilot Study using targeted therapy in NSCLC. *Sci Rep.* 2016;6:33860.
35. Karlo CA, Di Paolo PL, Chaim J, Hakimi AA, Ostrovnya I, Russo P, et al. Radiogenomics of clear cell renal cell carcinoma: associations between CT imaging features and mutations. *Radiology.* 2014;270(2):464-71.
36. Balagurunathan Y, Kumar V, Gu Y, Kim J, Wang H, Liu Y, et al. Test-retest reproducibility analysis of lung CT image features. *J Digit Imaging.* 2014;27(6):805-23.
37. Huynh E, Coroller TP, Narayan V, Agrawal V, Hou Y, Romano J, et al. CT-based radiomic analysis of stereotactic body radiation therapy patients with lung cancer. *Radiother Oncol.* 2016;120(2):258-66.
38. Huynh E, Coroller T, Narayan V, Agrawal V, Hou Y, Romano J, et al. SU-F-R-53: CT-Based Radiomics Analysis of Non-Small Cell Lung Cancer Patients Treated with Stereotactic Body Radiation Therapy. *Med Phys.* 2016;43(6):3385.
39. Yip C, Davnall F, Kozarski R, Landau DB, Cook GJ, Ross P, et al. Assessment of changes in tumor heterogeneity following neoadjuvant chemotherapy in primary esophageal cancer. *Dis Esophagus.* 2015;28(2):172-9.
40. Smith G, Carroll L, Aboagye EO. New frontiers in the design and synthesis of imaging probes for PET oncology: current challenges and future directions. *Mol Imaging Biol.* 2012;14(6):653-66.
41. Rajendran JG, Mankoff DA, O'Sullivan F, Peterson LM, Schwartz DL, Conrad EU, et al. Hypoxia and glucose metabolism in malignant tumors: evaluation by [18F]fluoromisonidazole and [18F]fluorodeoxyglucose positron emission tomography imaging. *Clin Cancer Res.* 2004;10(7):2245-52.

42. Nair VS, Gevaert O, Davidzon G, Napel S, Graves EE, Hoang CD, et al. Prognostic PET 18F-FDG uptake imaging features are associated with major oncogenomic alterations in patients with resected non-small cell lung cancer. *Cancer Res.* 2012;72(15):3725-34.
43. Higgins KA, Hoang JK, Roach MC, Chino J, Yoo DS, Turkington TG, et al. Analysis of pretreatment FDG-PET SUV parameters in head-and-neck cancer: tumor SUVmean has superior prognostic value. *Int J Radiat Oncol Biol Phys.* 2012;82(2):548-53.
44. Rizk N, Downey RJ, Akhurst T, Gonen M, Bains MS, Larson S, et al. Preoperative 18[F]-fluorodeoxyglucose positron emission tomography standardized uptake values predict survival after esophageal adenocarcinoma resection. *Ann Thorac Surg.* 2006;81(3):1076-81.
45. Dong X, Xing L, Wu P, Fu Z, Wan H, Li D, et al. Three-dimensional positron emission tomography image texture analysis of esophageal squamous cell carcinoma: relationship between tumor 18F-fluorodeoxyglucose uptake heterogeneity, maximum standardized uptake value, and tumor stage. *Nucl Med Commun.* 2013;34(1):40-6.
46. Yip SS, Coroller TP, Sanford NN, Mamon H, Aerts HJ, Berbeco RI. Relationship between the Temporal Changes in Positron-Emission-Tomography-Imaging-Based Textural Features and Pathologic Response and Survival in Esophageal Cancer Patients. *Front Oncol.* 2016;6:72.
47. Tixier F, Hatt M, Valla C, Fleury V, Lamour C, Ezzouhri S, et al. Visual versus quantitative assessment of intratumor 18F-FDG PET uptake heterogeneity: prognostic value in non-small cell lung cancer. *J Nucl Med.* 2014;55(8):1235-41.
48. Cheng NM, Fang YH, Lee LY, Chang JT, Tsan DL, Ng SH, et al. Zone-size nonuniformity of 18F-FDG PET regional textural features predicts survival in patients with oropharyngeal cancer. *Eur J Nucl Med Mol Imaging.* 2015;42(3):419-28.
49. Gutman DA, Dunn WD, Jr., Grossmann P, Cooper LA, Holder CA, Ligon KL, et al. Somatic mutations associated with MRI-derived volumetric features in glioblastoma. *Neuroradiology.* 2015;57(12):1227-37.
50. Naeini KM, Pope WB, Cloughesy TF, Harris RJ, Lai A, Eskin A, et al. Identifying the mesenchymal molecular subtype of glioblastoma using quantitative volumetric analysis of anatomic magnetic resonance images. *Neuro Oncol.* 2013;15(5):626-34.
51. Mahmoud-Ghoneim D, Toussaint G, Constans JM, de Certaines JD. Three dimensional texture analysis in MRI: a preliminary evaluation in gliomas. *Magn Reson Imaging.* 2003;21(9):983-7.
52. Kjaer L, Ring P, Thomsen C, Henriksen O. Texture analysis in quantitative MR imaging. Tissue characterisation of normal brain and intracranial tumours at 1.5 T. *Acta Radiol.* 1995;36(2):127-35.
53. Coroller T, Bi W, Abedalthagafi M, Aizer A, Wu W, Greenwald N, et al. SU-D-207B-02: Early Grade Classification in Meningioma Patients Combining Radiomics and Semantics Data. *Med Phys.* 2016;43(6):3348-9.
54. Wang J, Kato F, Oyama-Manabe N, Li R, Cui Y, Tha KK, et al. Identifying Triple-Negative Breast Cancer Using Background Parenchymal Enhancement Heterogeneity on Dynamic Contrast-Enhanced MRI: A Pilot Radiomics Study. *PLoS One.* 2015;10(11):e0143308.
55. Khalvati F, Wong A, Haider MA. Automated prostate cancer detection via comprehensive multi-parametric magnetic resonance imaging texture feature models. *BMC Med Imaging.* 2015;15:27.
56. Cameron A, Khalvati F, Haider MA, Wong A. MAPS: A Quantitative Radiomics Approach for Prostate Cancer Detection. *IEEE Trans Biomed Eng.* 2016;63(6):1145-56.
57. Nie K, Shi L, Chen Q, Hu X, Jabbour SK, Yue N, et al. Rectal Cancer: Assessment of Neoadjuvant Chemoradiation Outcome based on Radiomics of Multiparametric MRI. *Clin Cancer Res.* 2016;22(21):5256-64.
58. Diehn M, Nardini C, Wang DS, McGovern S, Jayaraman M, Liang Y, et al. Identification of noninvasive imaging surrogates for brain tumor gene-expression modules. *Proc Natl Acad Sci U S A.* 2008;105(13):5213-8.
59. Peng SL, Chen CF, Liu HL, Lui CC, Huang YJ, Lee TH, et al. Analysis of parametric histogram from dynamic contrast-enhanced MRI: application in evaluating brain tumor response to radiotherapy. *NMR Biomed.* 2013;26(4):443-50.
60. Li H, Zhu Y, Burnside ES, Drukker K, Hoadley KA, Fan C, et al. MR Imaging Radiomics Signatures for Predicting the Risk of Breast Cancer Recurrence as Given by Research Versions of MammaPrint, Oncotype DX, and PAM50 Gene Assays. *Radiology.* 2016;281(2):382-91.

61. Lopez CJ, Nagornaya N, Parra NA, Kwon D, Ishkanian F, Markoe AM, et al. Association of Radiomics and Metabolic Tumor Volumes in Radiation Treatment of Glioblastoma Multiforme. *Int J Radiat Oncol Biol Phys*. 2016.
62. Prasanna P, Patel J, Partovi S, Madabhushi A, Tiwari P. Radiomic features from the peritumoral brain parenchyma on treatment-naive multi-parametric MR imaging predict long versus short-term survival in glioblastoma multiforme: Preliminary findings. *Eur Radiol*. 2016.
63. Baek HJ, Kim HS, Kim N, Choi YJ, Kim YJ. Percent change of perfusion skewness and kurtosis: a potential imaging biomarker for early treatment response in patients with newly diagnosed glioblastomas. *Radiology*. 2012;264(3):834-43.
64. Shukla-Dave A, Lee NY, Jansen JF, Thaler HT, Stambuk HE, Fury MG, et al. Dynamic contrast-enhanced magnetic resonance imaging as a predictor of outcome in head-and-neck squamous cell carcinoma patients with nodal metastases. *Int J Radiat Oncol Biol Phys*. 2012;82(5):1837-44.
65. Gnep K, Fargeas A, Gutierrez-Carvajal RE, Commandeur F, Mathieu R, Ospina JD, et al. Haralick textural features on T2-weighted MRI are associated with biochemical recurrence following radiotherapy for peripheral zone prostate cancer. *J Magn Reson Imaging*. 2017;45(1):103-17.
66. Vignati A, Mazzetti S, Giannini V, Russo F, Bollito E, Porpiglia F, et al. Texture features on T2-weighted magnetic resonance imaging: new potential biomarkers for prostate cancer aggressiveness. *Phys Med Biol*. 2015;60(7):2685-701.
67. Viswanath SE, Bloch NB, Chappelow JC, Toth R, Rofsky NM, Genega EM, et al. Central gland and peripheral zone prostate tumors have significantly different quantitative imaging signatures on 3 Tesla endorectal, in vivo T2-weighted MR imagery. *J Magn Reson Imaging*. 2012;36(1):213-24.
68. King AD, Chow KK, Yu KH, Mo FK, Yeung DK, Yuan J, et al. Head and neck squamous cell carcinoma: diagnostic performance of diffusion-weighted MR imaging for the prediction of treatment response. *Radiology*. 2013;266(2):531-8.
69. Grossmann P, Narayan V, Huang R, Aerts H. TU-D-207B-07: Radiomic Response Assessment for Recurrent Glioblastoma Treated with Bevacizumab in the BRAIN Trial. *Med Phys*. 2016;43(6):3751-2.
70. Mussurakis S, Buckley DL, Coady AM, Turnbull LW, Horsman A. Observer variability in the interpretation of contrast enhanced MRI of the breast. *Br J Radiol*. 1996;69(827):1009-16.
71. Tixier F, Groves AM, Goh V, Hatt M, Ingrand P, Le Rest CC, et al. Correlation of intra-tumor 18F-FDG uptake heterogeneity indices with perfusion CT derived parameters in colorectal cancer. *PLoS One*. 2014;9(6):e99567.
72. Vallieres M, Freeman CR, Skamene SR, El Naqa I. A radiomics model from joint FDG-PET and MRI texture features for the prediction of lung metastases in soft-tissue sarcomas of the extremities. *Phys Med Biol*. 2015;60(14):5471-96.
73. Prasanna P, Tiwari P, Madabhushi A. Co-occurrence of Local Anisotropic Gradient Orientations (CoLIAGE): A new radiomics descriptor. *Sci Rep*. 2016;6:37241.
74. Fave X, Mackin D, Yang J, Zhang J, Fried D, Balter P, et al. Can radiomics features be reproducibly measured from CBCT images for patients with non-small cell lung cancer? *Med Phys*. 2015;42(12):6784-97.
75. Yang X, Tridandapani S, Beitler JJ, Yu DS, Yoshida EJ, Curran WJ, et al. Ultrasound histogram assessment of parotid gland injury following head-and-neck radiotherapy: a feasibility study. *Ultrasound Med Biol*. 2012;38(9):1514-21.
76. Zhang Q, Xiao Y, Chen S, Wang C, Zheng H. Quantification of elastic heterogeneity using contourlet-based texture analysis in shear-wave elastography for breast tumor classification. *Ultrasound Med Biol*. 2015;41(2):588-600.
77. Park AY, Son EJ, Han K, Youk JH, Kim JA, Park CS. Shear wave elastography of thyroid nodules for the prediction of malignancy in a large scale study. *Eur J Radiol*. 2015;84(3):407-12.
78. Zhang Q, Xiao Y, Suo J, Shi J, Yu J, Guo Y, et al. Sonoelastomics for Breast Tumor Classification: A Radiomics Approach with Clustering-Based Feature Selection on Sonoelastography. *Ultrasound Med Biol*. 2017;43(5):1058-69.
79. Velazquez ER, Parmar C, Jermoumi M, Mak RH, van Baardwijk A, Fennessy FM, et al. Volumetric CT-based segmentation of NSCLC using 3D-Slicer. *Sci Rep*. 2013;3:3529.
80. Parmar C, Rios Velazquez E, Leijenaar R, Jermoumi M, Carvalho S, Mak RH, et al. Robust Radiomics feature quantification using semiautomatic volumetric segmentation. *PLoS One*. 2014;9(7):e102107.

81. Polan DF, Brady SL, Kaufman RA. Tissue segmentation of computed tomography images using a Random Forest algorithm: a feasibility study. *Phys Med Biol*. 2016;61(17):6553-69.
82. Hatt M, Cheze le Rest C, Turzo A, Roux C, Visvikis D. A fuzzy locally adaptive Bayesian segmentation approach for volume determination in PET. *IEEE Trans Med Imaging*. 2009;28(6):881-93.
83. Way TW, Hadjiiski LM, Sahiner B, Chan HP, Cascade PN, Kazerooni EA, et al. Computer-aided diagnosis of pulmonary nodules on CT scans: segmentation and classification using 3D active contours. *Med Phys*. 2006;33(7):2323-37.
84. Rios Velazquez E, Liu Y, Parmar C, Narayan V, Gillies R, Aerts H. MO-DE-207B-08: Radiomic CT Features Complement Semantic Annotations to Predict EGFR Mutations in Lung Adenocarcinomas. *Med Phys*. 2016;43(6):3706.
85. Qian W, Sun W, Zheng B. Improving the efficacy of mammography screening: the potential and challenge of developing new computer-aided detection approaches. *Expert Rev Med Devices*. 2015;12(5):497-9.
86. Xu R, Kido S, Suga K, Hirano Y, Tachibana R, Muramatsu K, et al. Texture analysis on (18)F-FDG PET/CT images to differentiate malignant and benign bone and soft-tissue lesions. *Ann Nucl Med*. 2014;28(9):926-35.
87. Cui S, Mao L, Jiang J, Liu C, Xiong S. Automatic Semantic Segmentation of Brain Gliomas from MRI Images Using a Deep Cascaded Neural Network. *J Healthc Eng*. 2018;2018:4940593.
88. Shiradkar R, Podder TK, Alghary A, Viswanath S, Ellis RJ, Madabhushi A. Radiomics based targeted radiotherapy planning (Rad-TRaP): a computational framework for prostate cancer treatment planning with MRI. *Radiat Oncol*. 2016;11(1):148.
89. Kang J, Schwartz R, Flickinger J, Beriwal S. Machine Learning Approaches for Predicting Radiation Therapy Outcomes: A Clinician's Perspective. *Int J Radiat Oncol Biol Phys*. 2015;93(5):1127-35.
90. Huynh BQ, Li H, Giger ML. Digital mammographic tumor classification using transfer learning from deep convolutional neural networks. *J Med Imaging (Bellingham)*. 2016;3(3):034501.
91. Lambin P, Roelofs E, Reymen B, Velazquez ER, Buijssen J, Zegers CM, et al. 'Rapid Learning health care in oncology' - an approach towards decision support systems enabling customised radiotherapy'. *Radiother Oncol*. 2013;109(1):159-64.
92. Johansen R, Jensen LR, Rydland J, Goa PE, Kvistad KA, Bathen TF, et al. Predicting survival and early clinical response to primary chemotherapy for patients with locally advanced breast cancer using DCE-MRI. *J Magn Reson Imaging*. 2009;29(6):1300-7.
93. Li H, Zhu Y, Burnside ES, Huang E, Drukker K, Hoadley KA, et al. Quantitative MRI radiomics in the prediction of molecular classifications of breast cancer subtypes in the TCGA/TCIA data set. *NPJ Breast Cancer*. 2016;2.
94. Ellingson BM, Lai A, Harris RJ, Selfridge JM, Yong WH, Das K, et al. Probabilistic radiographic atlas of glioblastoma phenotypes. *AJNR Am J Neuroradiol*. 2013;34(3):533-40.
95. Colen RR, Hassan I, Elshafeey N, Zinn PO. Shedding Light on the 2016 World Health Organization Classification of Tumors of the Central Nervous System in the Era of Radiomics and Radiogenomics. *Magn Reson Imaging Clin N Am*. 2016;24(4):741-9.
96. Chen W, Silverman DH, Delaloye S, Czernin J, Kamdar N, Pope W, et al. 18F-FDOPA PET imaging of brain tumors: comparison study with 18F-FDG PET and evaluation of diagnostic accuracy. *J Nucl Med*. 2006;47(6):904-11.
97. Karunanithi S, Sharma P, Kumar A, Khangembam BC, Bandopadhyaya GP, Kumar R, et al. 18F-FDOPA PET/CT for detection of recurrence in patients with glioma: prospective comparison with 18F-FDG PET/CT. *Eur J Nucl Med Mol Imaging*. 2013;40(7):1025-35.
98. Pota M, Scalco E, Sanguineti G, Farneti A, Cattaneo GM, Rizzo G, et al. Early prediction of radiotherapy-induced parotid shrinkage and toxicity based on CT radiomics and fuzzy classification. *Artif Intell Med*. 2017;81:41-53.
99. Yang X, Tridandapani S, Beitler JJ, Yu DS, Yoshida EJ, Curran WJ, et al. Ultrasound GLCM texture analysis of radiation-induced parotid-gland injury in head-and-neck cancer radiotherapy: an in vivo study of late toxicity. *Med Phys*. 2012;39(9):5732-9.
100. Carvalho S, Leijenaar RTH, Troost EGC, van Elmpt W, Muratet JP, Denis F, et al. Early variation of FDG-PET radiomics features in NSCLC is related to overall survival - the "delta radiomics" concept. *Radiotherapy and Oncology*. 2016;118:S20-S1.

101. Goh V, Ganeshan B, Nathan P, Juttla JK, Vinayan A, Miles KA. Assessment of response to tyrosine kinase inhibitors in metastatic renal cell cancer: CT texture as a predictive biomarker. *Radiology*. 2011;261(1):165-71.
102. Rao SX, Lambregts DM, Schnerr RS, Beckers RC, Maas M, Albarello F, et al. CT texture analysis in colorectal liver metastases: A better way than size and volume measurements to assess response to chemotherapy? *United European Gastroenterol J*. 2016;4(2):257-63.
103. Cunliffe A, Armato SG, 3rd, Castillo R, Pham N, Guerrero T, Al-Hallaq HA. Lung texture in serial thoracic computed tomography scans: correlation of radiomics-based features with radiation therapy dose and radiation pneumonitis development. *Int J Radiat Oncol Biol Phys*. 2015;91(5):1048-56.
104. Fave X, Zhang L, Yang J, Mackin D, Balter P, Gomez D, et al. Delta-radiomics features for the prediction of patient outcomes in non-small cell lung cancer. *Sci Rep*. 2017;7(1):588.
105. van den Burg EL, van Hoof M, Postma AA, Janssen AM, Stokroos RJ, Kingma H, et al. An Exploratory Study to Detect Meniere's Disease in Conventional MRI Scans Using Radiomics. *Front Neurol*. 2016;7:190.
106. van Timmeren JE, Leijenaar RTH, van Elmpt W, Wang J, Zhang Z, Dekker A, et al. Test-Retest Data for Radiomics Feature Stability Analysis: Generalizable or Study-Specific? *Tomography*. 2016;2(4):361-5.
107. Saeedi E, Dezhkam A, Beigi J, Rastegar S, Yousefi Z, Mehdipour LA, et al. Radiomic Feature Robustness and Reproducibility in Quantitative Bone Radiography: A Study on Radiologic Parameter Changes. *J Clin Densitom*. 2018.
108. McKinley R, Hung F, Wiest R, Liebeskind DS, Scalzo F. A Machine Learning Approach to Perfusion Imaging With Dynamic Susceptibility Contrast MR. *Front Neurol*. 2018;9:717.
109. Zaidi H, El Naqa I. PET-guided delineation of radiation therapy treatment volumes: a survey of image segmentation techniques. *Eur J Nucl Med Mol Imaging*. 2010;37(11):2165-87.
110. Lee JA. Segmentation of positron emission tomography images: some recommendations for target delineation in radiation oncology. *Radiother Oncol*. 2010;96(3):302-7.
111. Hatt M, Tixier F, Cheze Le Rest C, Pradier O, Visvikis D. Robustness of intratumour (1)(8)F-FDG PET uptake heterogeneity quantification for therapy response prediction in oesophageal carcinoma. *Eur J Nucl Med Mol Imaging*. 2013;40(11):1662-71.
112. Zhang J, Barboriak DP, Hobbs H, Mazurowski MA. A fully automatic extraction of magnetic resonance image features in glioblastoma patients. *Med Phys*. 2014;41(4):042301.
113. He L, Huang Y, Ma Z, Liang C, Liang C, Liu Z. Effects of contrast-enhancement, reconstruction slice thickness and convolution kernel on the diagnostic performance of radiomics signature in solitary pulmonary nodule. *Sci Rep*. 2016;6:34921.
114. Bogowicz M, Riesterer O, Bundschuh RA, Veit-Haibach P, Hullner M, Studer G, et al. Stability of radiomic features in CT perfusion maps. *Phys Med Biol*. 2016;61(24):8736-49.
115. Fave X, Cook M, Frederick A, Zhang L, Yang J, Fried D, et al. Preliminary investigation into sources of uncertainty in quantitative imaging features. *Comput Med Imaging Graph*. 2015;44:54-61.
116. Huynh E, Coroller T, Narayan V, Agrawal V, Romano J, Franco I, et al. SU-F-R-52: A Comparison of the Performance of Radiomic Features From Free Breathing and 4DCT Scans in Predicting Disease Recurrence in Lung Cancer SBRT Patients. *Med Phys*. 2016;43(6):3385.
117. Cheng NM, Fang YH, Yen TC. The promise and limits of PET texture analysis. *Ann Nucl Med*. 2013;27(9):867-9.
118. Soret M, Bacharach SL, Buvat I. Partial-volume effect in PET tumor imaging. *J Nucl Med*. 2007;48(6):932-45.
119. Boellaard R, Delgado-Bolton R, Oyen WJ, Giammarile F, Tatsch K, Eschner W, et al. FDG PET/CT: EANM procedure guidelines for tumour imaging: version 2.0. *Eur J Nucl Med Mol Imaging*. 2015;42(2):328-54.
120. Doumou G, Siddique M, Tsoumpas C, Goh V, Cook GJ. The precision of textural analysis in (18)F-FDG-PET scans of oesophageal cancer. *Eur Radiol*. 2015;25(9):2805-12.
121. Leijenaar RT, Nalbantov G, Carvalho S, van Elmpt WJ, Troost EG, Boellaard R, et al. The effect of SUV discretization in quantitative FDG-PET Radiomics: the need for standardized methodology in tumor texture analysis. *Sci Rep*. 2015;5:11075.
122. Narayana A, Chang J, Thakur S, Huang W, Karimi S, Hou B, et al. Use of MR spectroscopy and functional imaging in the treatment planning of gliomas. *Br J Radiol*. 2007;80(953):347-54.

123. Ellingson BM, Cloughesy TF, Lai A, Nghiemphu PL, Pope WB. Nonlinear registration of diffusion-weighted images improves clinical sensitivity of functional diffusion maps in recurrent glioblastoma treated with bevacizumab. *Magn Reson Med*. 2012;67(1):237-45.
124. Saad ZS, Glen DR, Chen G, Beauchamp MS, Desai R, Cox RW. A new method for improving functional-to-structural MRI alignment using local Pearson correlation. *Neuroimage*. 2009;44(3):839-48.
125. Chalkidou A, O'Doherty MJ, Marsden PK. False Discovery Rates in PET and CT Studies with Texture Features: A Systematic Review. *PLoS One*. 2015;10(5):e0124165.
126. Benjamini Y, Hochberg Y. Controlling the False Discovery Rate - a Practical and Powerful Approach to Multiple Testing. *J Roy Stat Soc B Met*. 1995;57(1):289-300.
127. Efron B. Bootstrap Methods: Another Look at the Jackknife. In: Kotz S, Johnson NL, editors. *Breakthroughs in Statistics: Methodology and Distribution*. New York, NY: Springer New York; 1992. p. 569-93.
128. Kim S, Dougherty ER, Barrera J, Chen Y, Bittner ML, Trent JM. Strong feature sets from small samples. *J Comput Biol*. 2002;9(1):127-46.
129. Balagurunathan Y, Gu Y, Wang H, Kumar V, Grove O, Hawkins S, et al. Reproducibility and Prognosis of Quantitative Features Extracted from CT Images. *Transl Oncol*. 2014;7(1):72-87.
130. Mishra D, Dash R, Rath AK, Acharya M. Feature selection in gene expression data using principal component analysis and rough set theory. *Adv Exp Med Biol*. 2011;696:91-100.
131. Court LE, Fave X, Mackin D, Lee J, Yang J, Zhang L. Computational resources for radiomics. *Translational Cancer Research*. 2016;5(4):340-8.
132. Deasy JO, Blanco AI, Clark VH. CERR: a computational environment for radiotherapy research. *Med Phys*. 2003;30(5):979-85.
133. Fang YH, Lin CY, Shih MJ, Wang HM, Ho TY, Liao CT, et al. Development and evaluation of an open-source software package "CGITA" for quantifying tumor heterogeneity with molecular images. *Biomed Res Int*. 2014;2014:248505.
134. Szczypinski PM, Strzelecki M, Materka A, Klepaczko A. MaZda--a software package for image texture analysis. *Comput Methods Programs Biomed*. 2009;94(1):66-76.
135. Zhang L, Fried DV, Fave XJ, Hunter LA, Yang J, Court LE. IBEX: an open infrastructure software platform to facilitate collaborative work in radiomics. *Med Phys*. 2015;42(3):1341-53.
136. Aerts H. MO-FG-207B-01: Thorax/Lung. *Med Phys*. 2016;43(6):3715.
137. Moons KG, Altman DG, Reitsma JB, Ioannidis JP, Macaskill P, Steyerberg EW, et al. Transparent Reporting of a multivariable prediction model for Individual Prognosis or Diagnosis (TRIPOD): explanation and elaboration. *Ann Intern Med*. 2015;162(1):W1-73.